GUDEPU LAXMI

31/05/2022 11:32:59

70 Years

Female

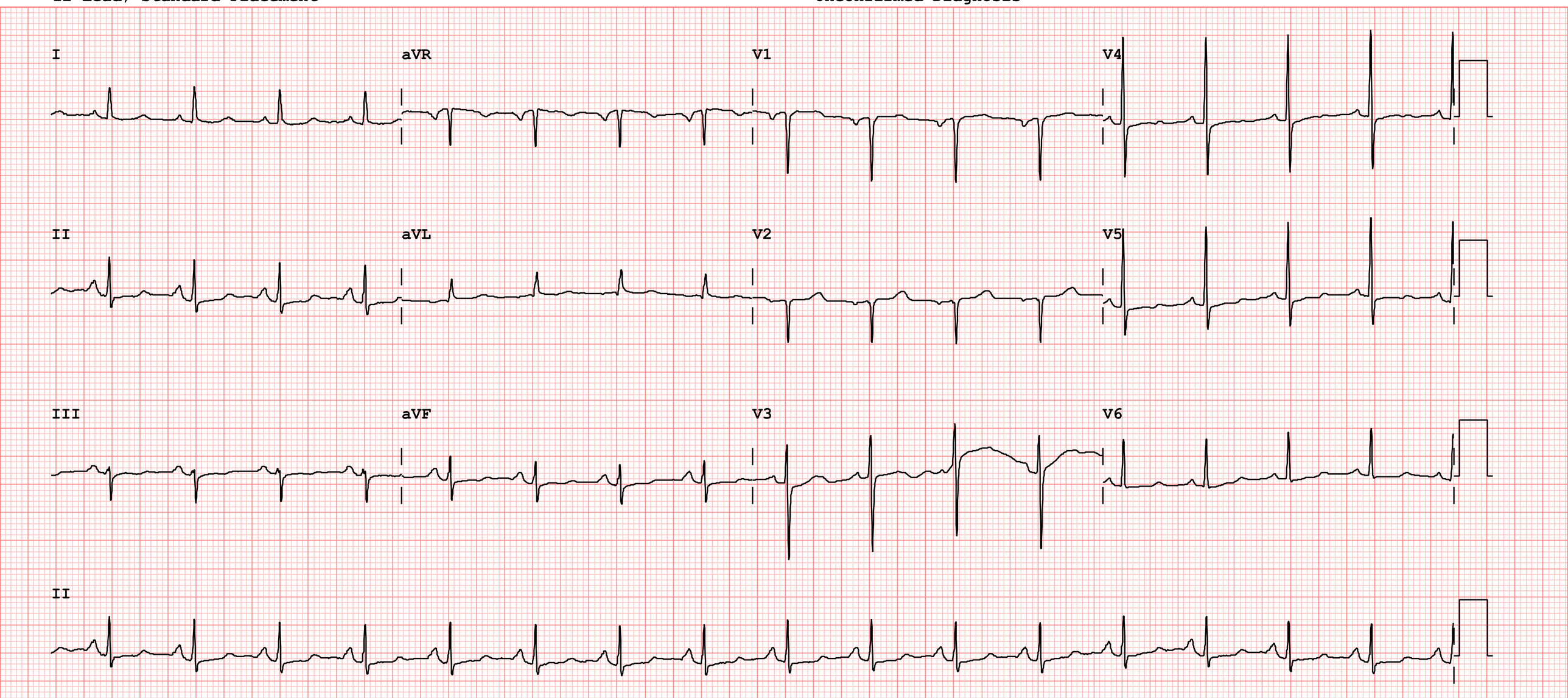
SRINIVASA HEART CENTRE,HNK,WGL.

Rate	100	. SINUS TACHYCARDIA	rate> 99
RR	600	. PROBABLE LEFT ATRIAL ENLARGEMENT	P >50mS, <-0.10mV V1
PR	137	. ANTEROSEPTAL INFARCT, OLD	Q >40mS, V1-V2
QRSD	67		
QT	318		
QTcB	411		
QTcF	377		
--AXIS--			
P	63		
QRS	10		
T	18		

- ABNORMAL ECG -

12 Lead; Standard Placement

Unconfirmed Diagnosis



Device:

Speed: 25 mm/sec

Limb: 10 mm/mV

Chest: 10.0 mm/mV

F 60~ 0.15-150 Hz

100B CL

P?